

1/13

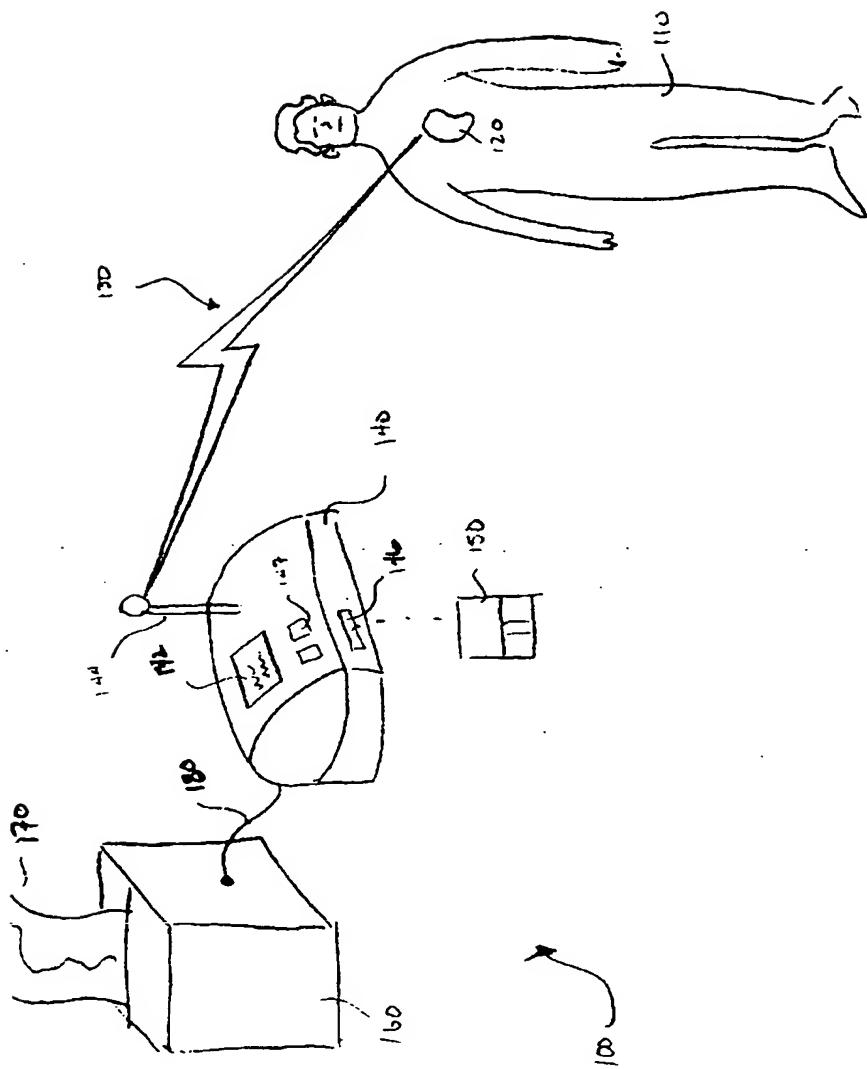

Fig. 1 (Prior. Aet.)

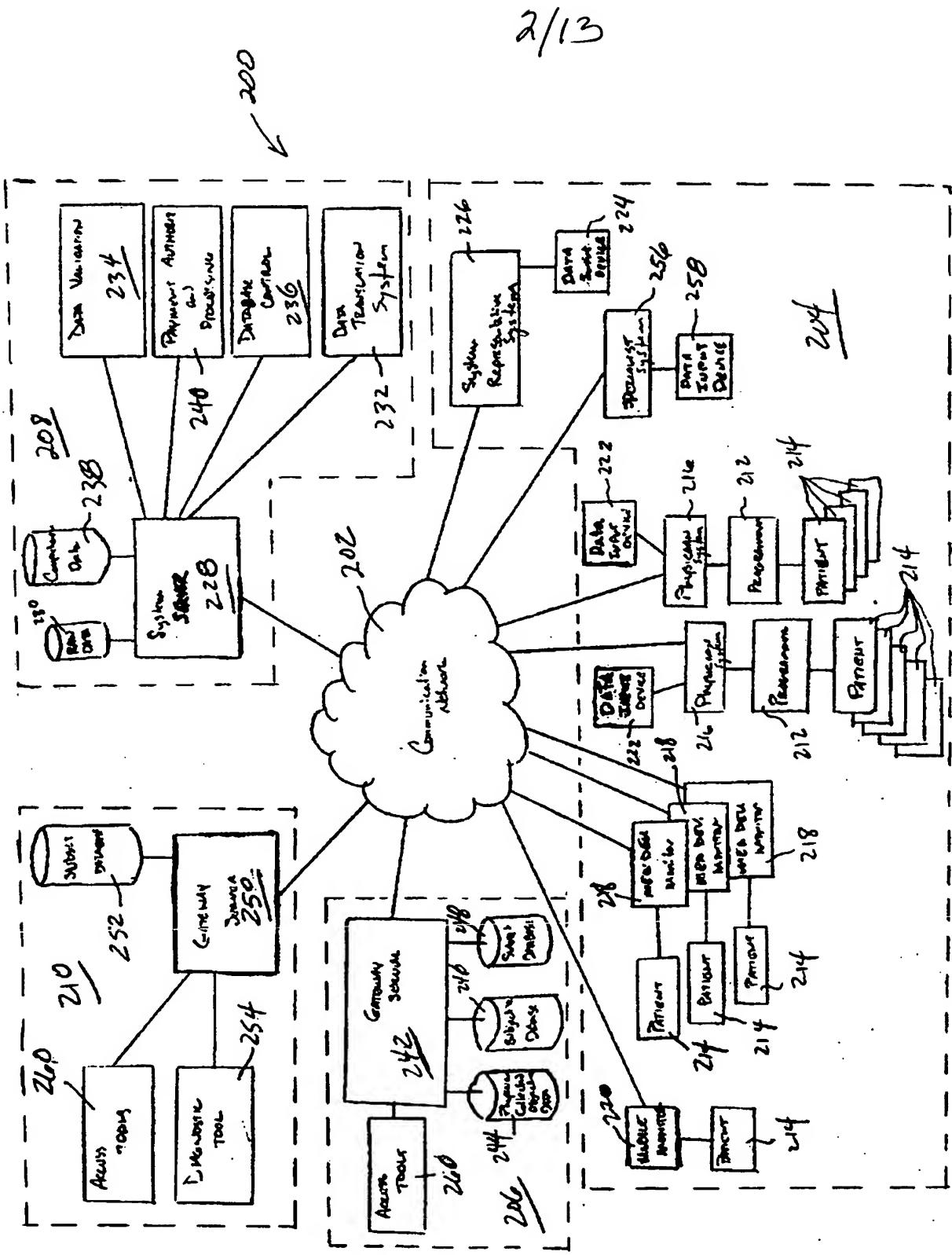

Fig. 2.

3/13

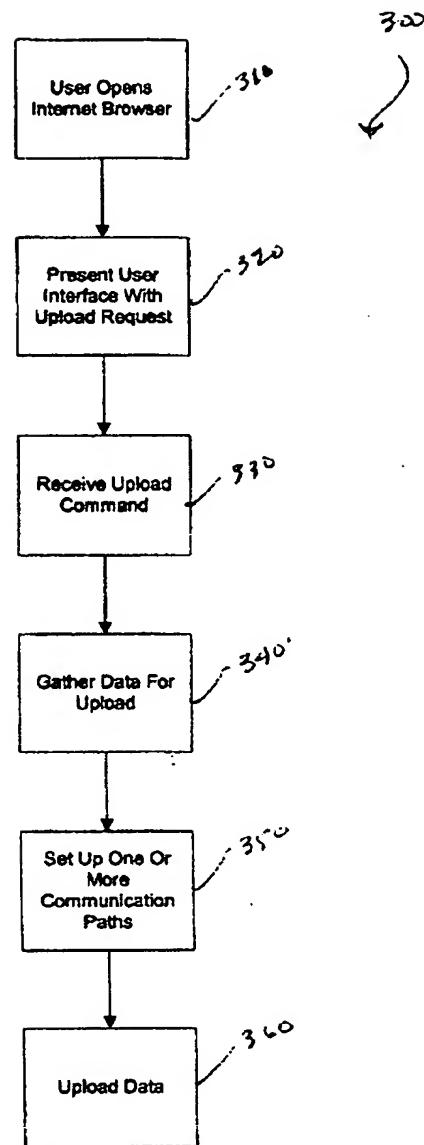

Fig. 3

4/13

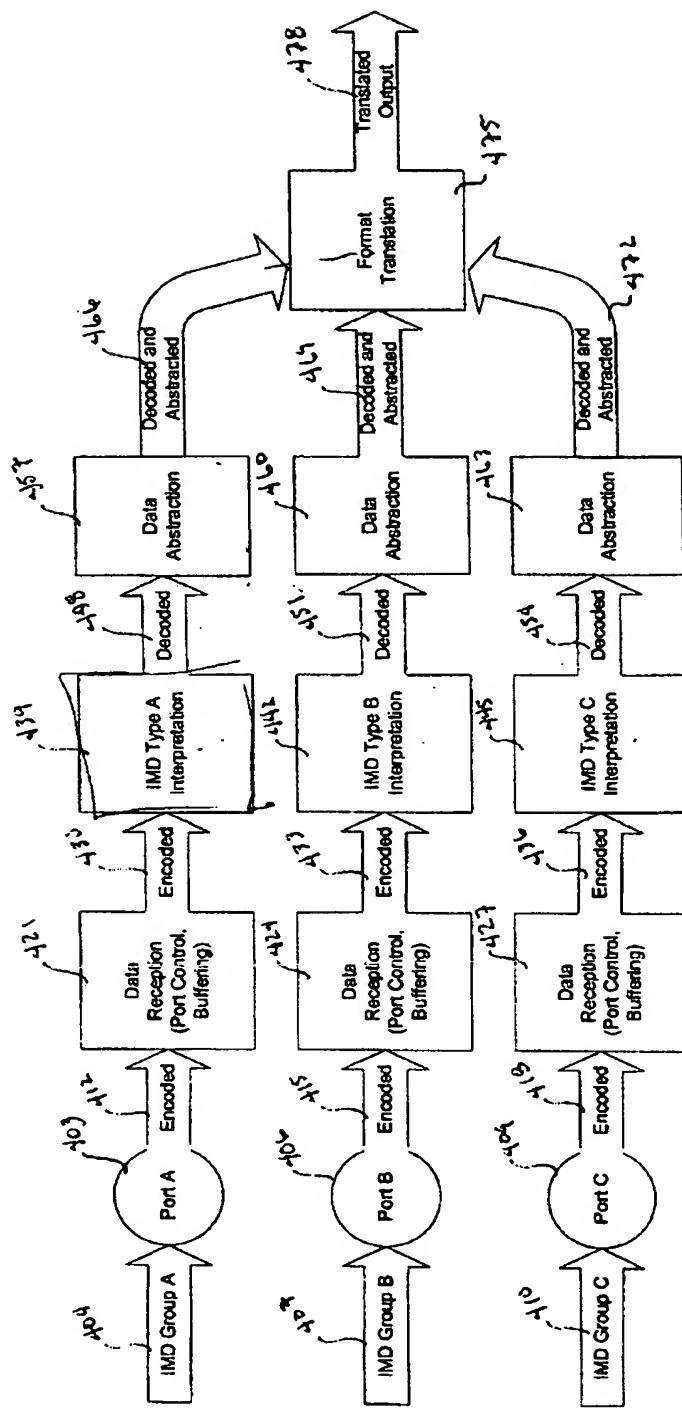

Fig. 4

5/13

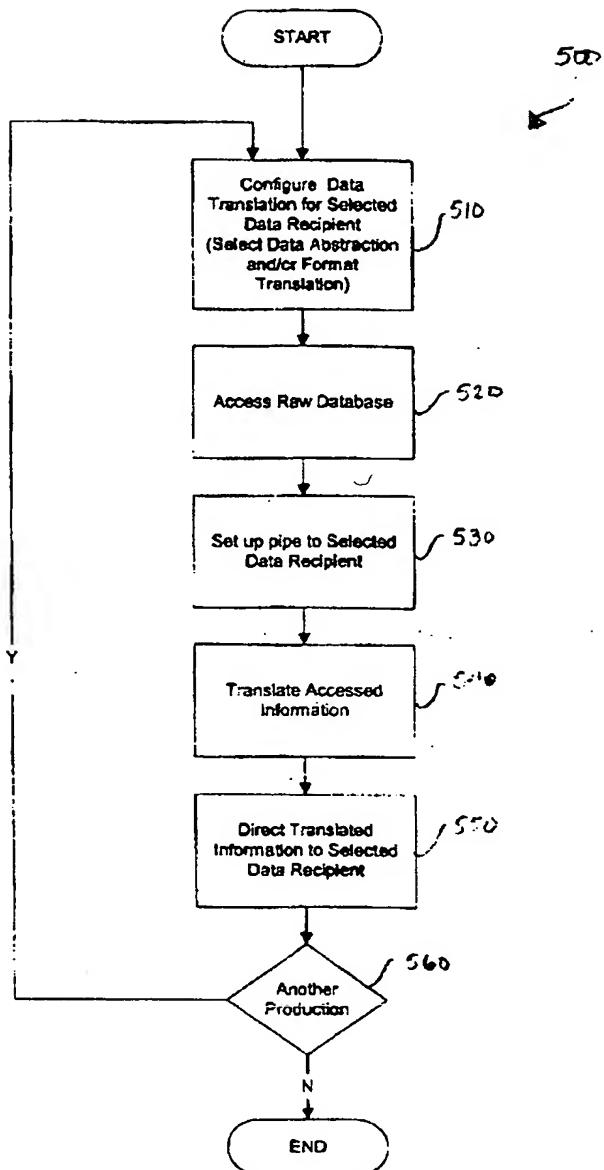

FIG. 5

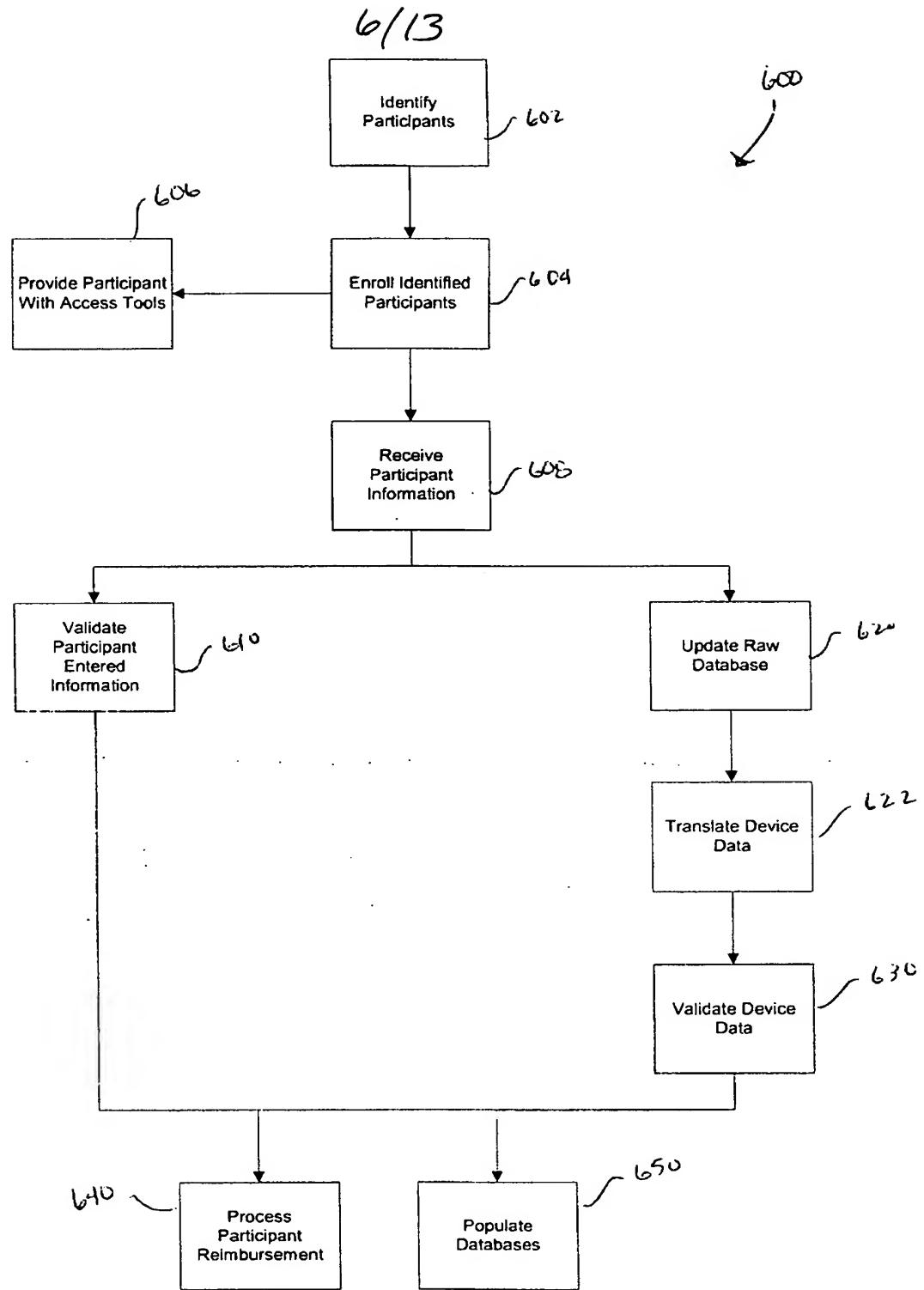

Fig. 6a

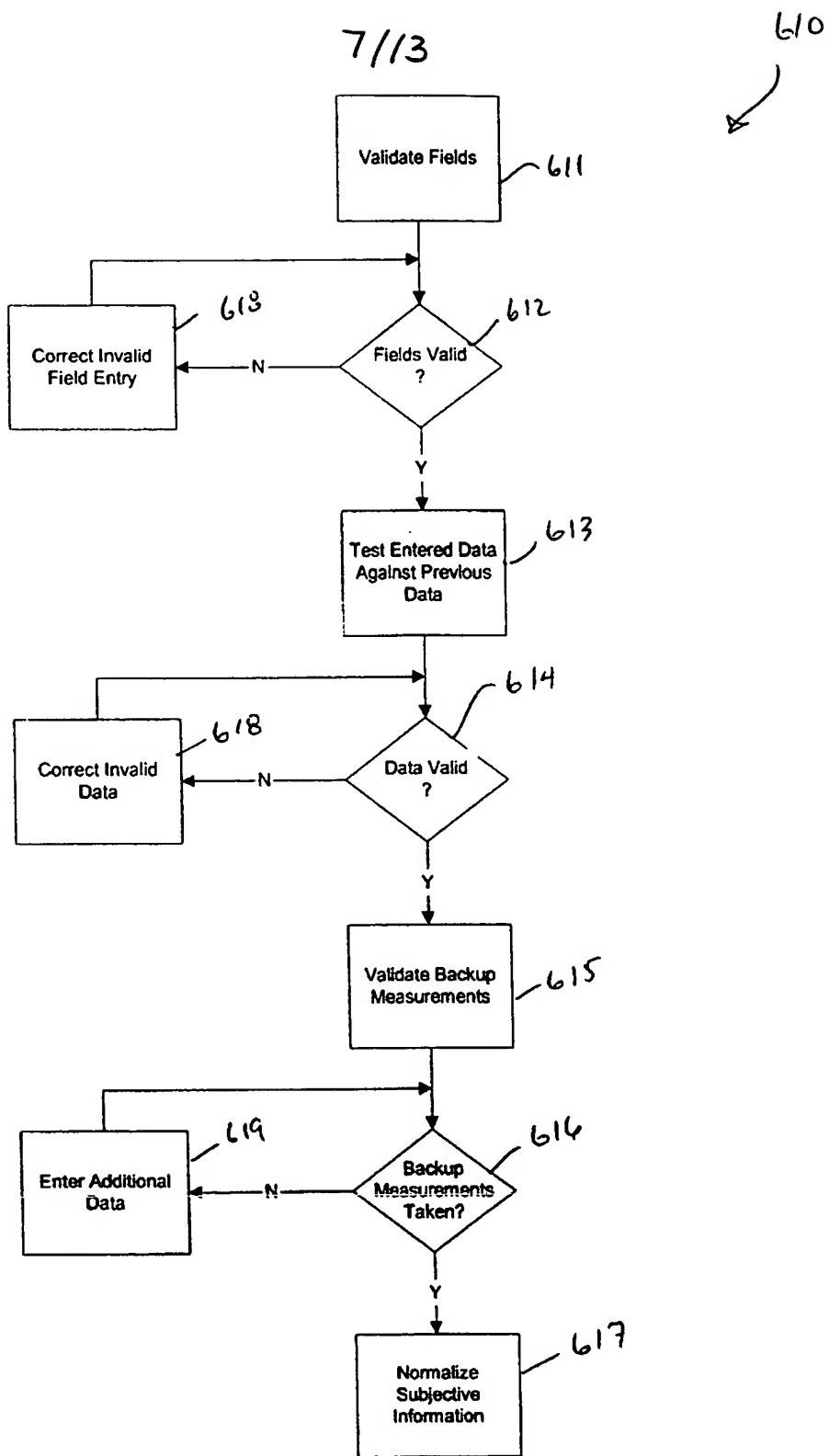

Fig. 6b

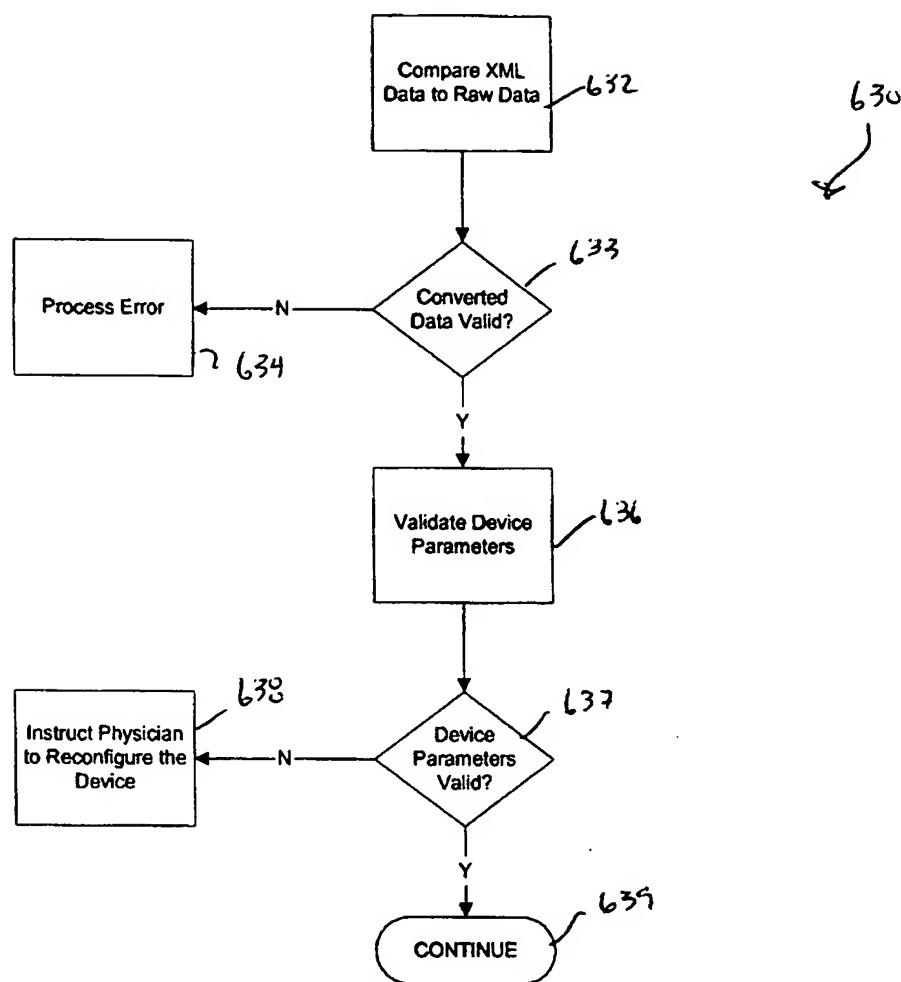

Fig. 6c

9/13

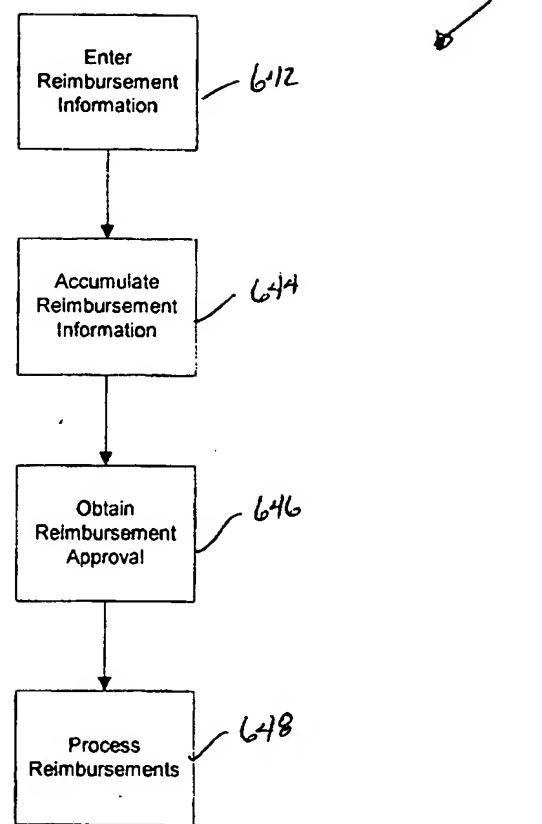

Fig. 6d

10/13

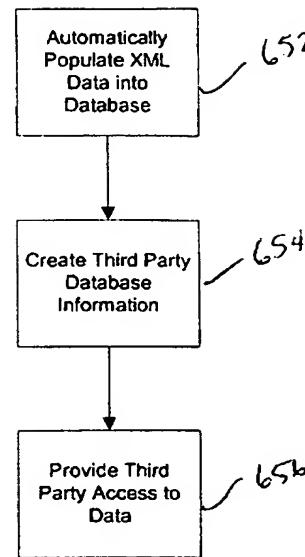

Fig. 6e

11/13

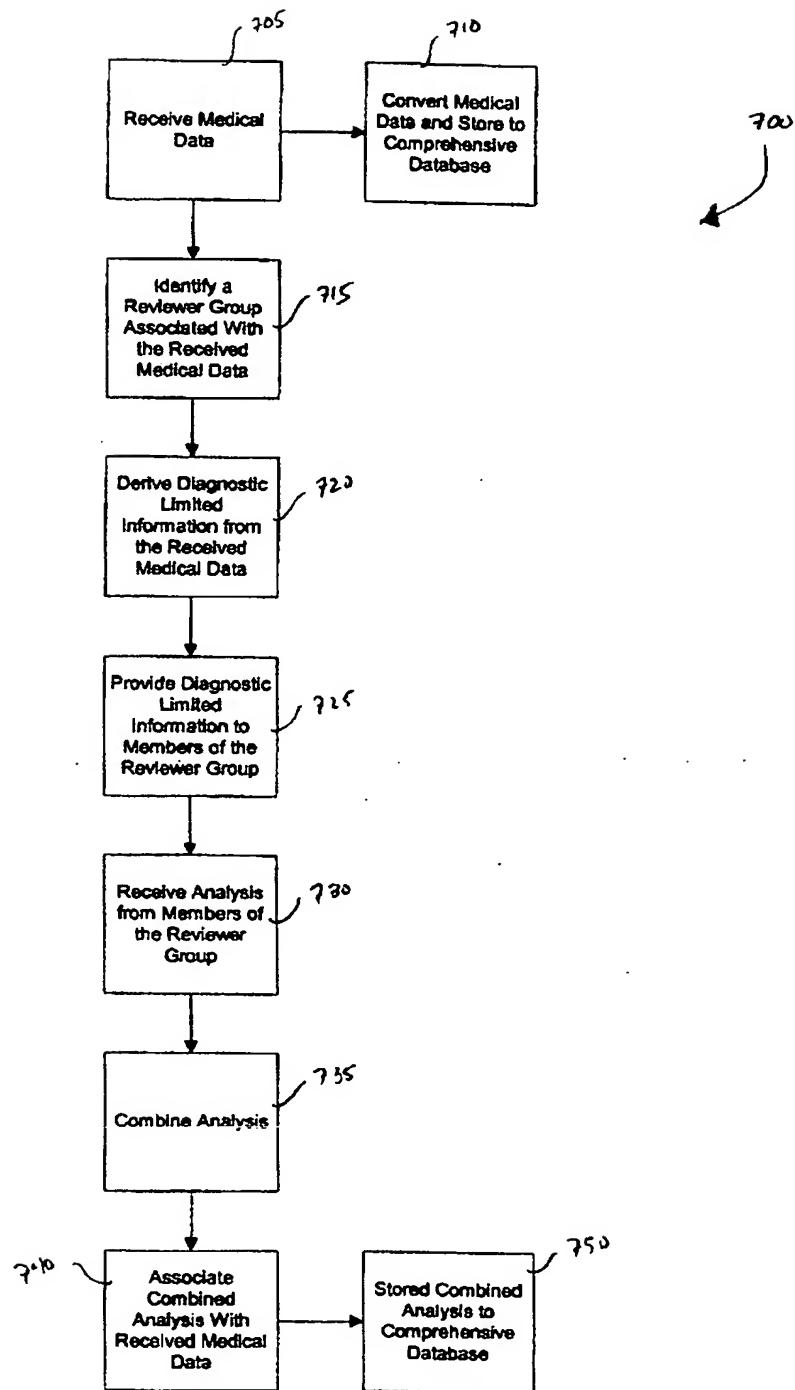

Fig. 7

12/13



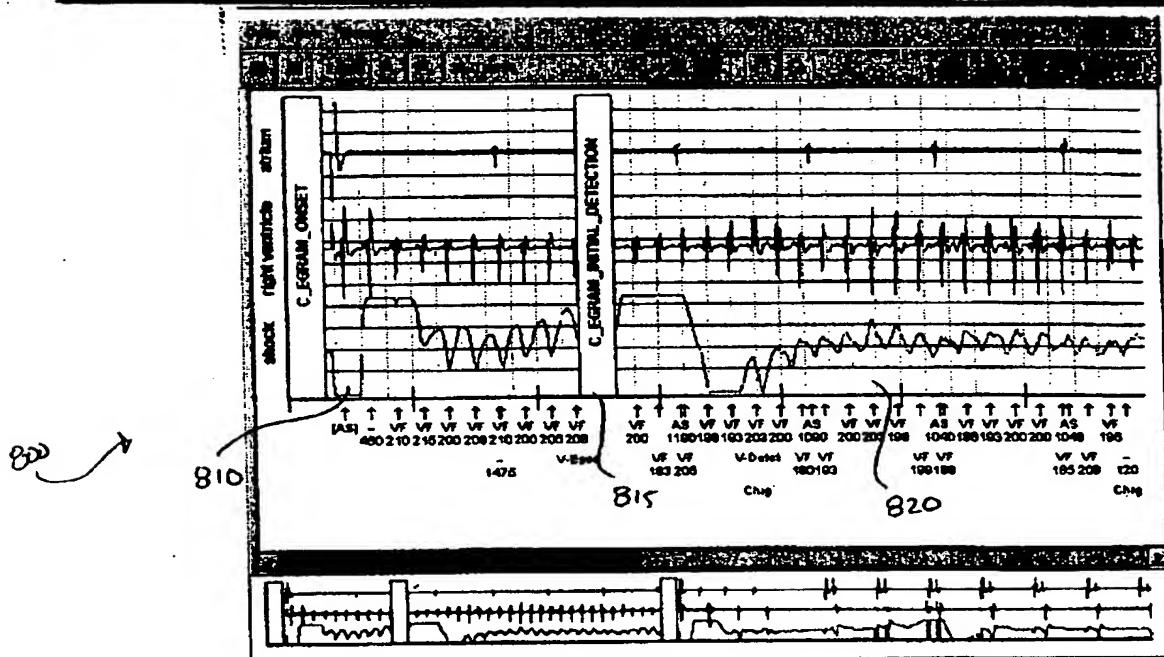

Please classify this EGM as one of the following arrhythmia types:

825

Notes

· 53

835

Fig. 8

BEST AVAILABLE COPY

13/13

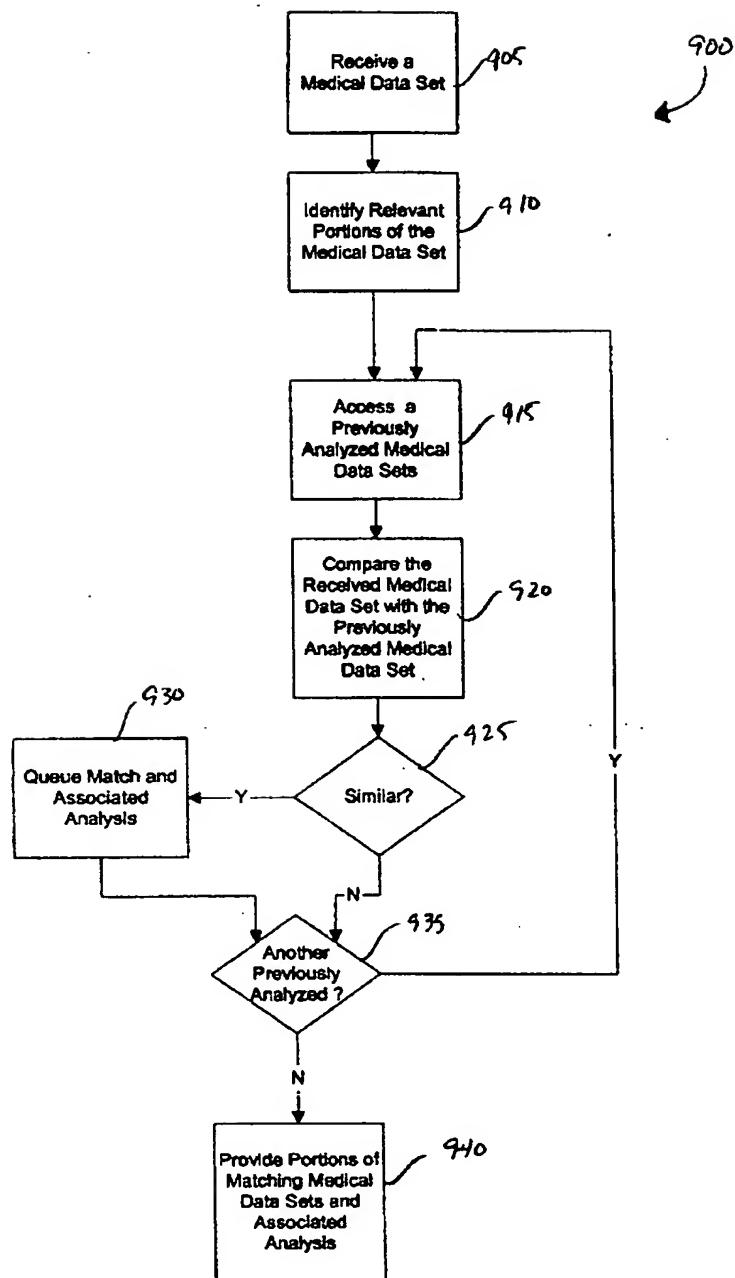

Fig. 9